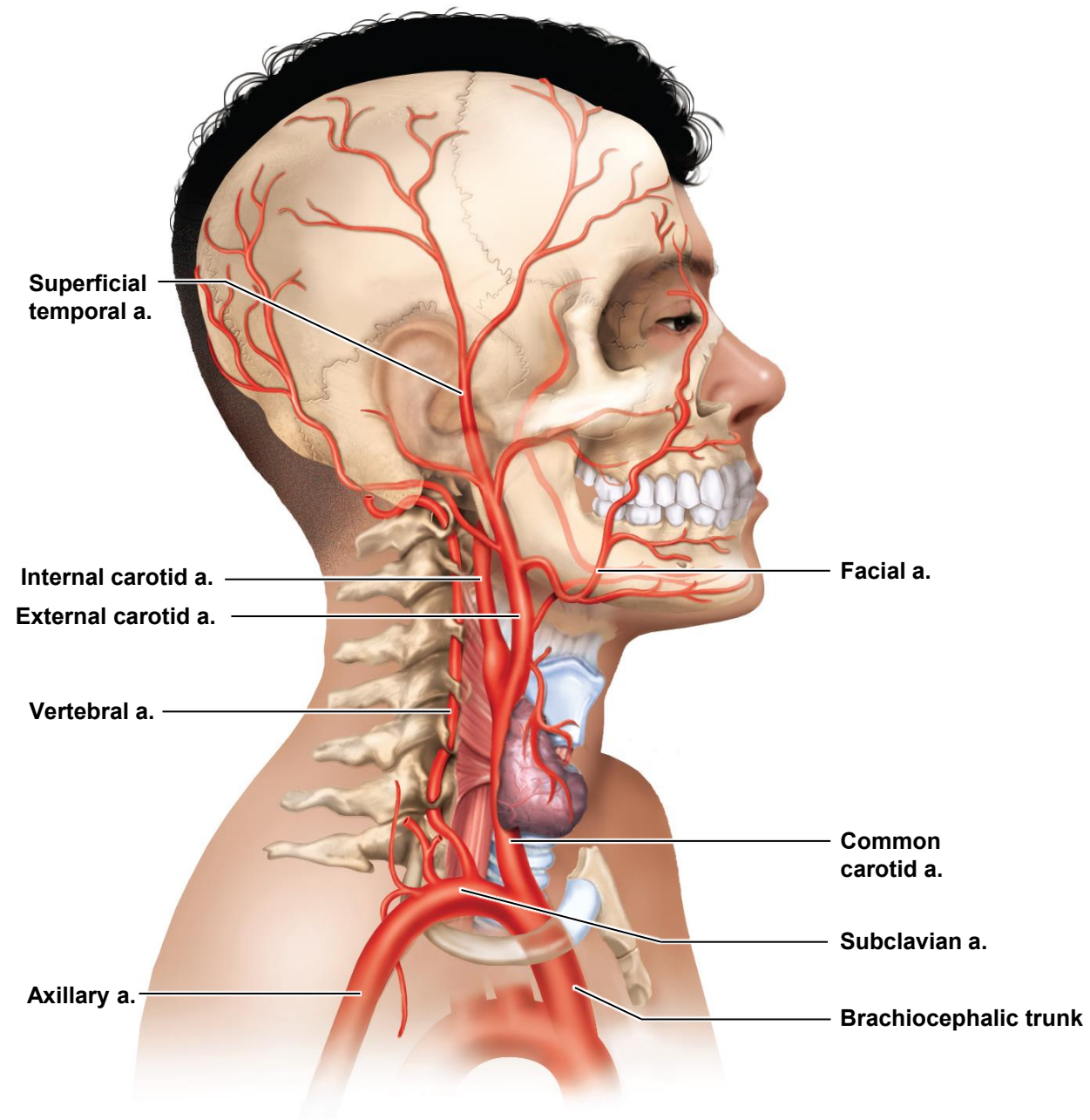




Lateral View of Arteries

Internal carotid artery

Superficial temporal artery

External carotid artery

Facial artery

Vertebral artery

Left common carotid artery





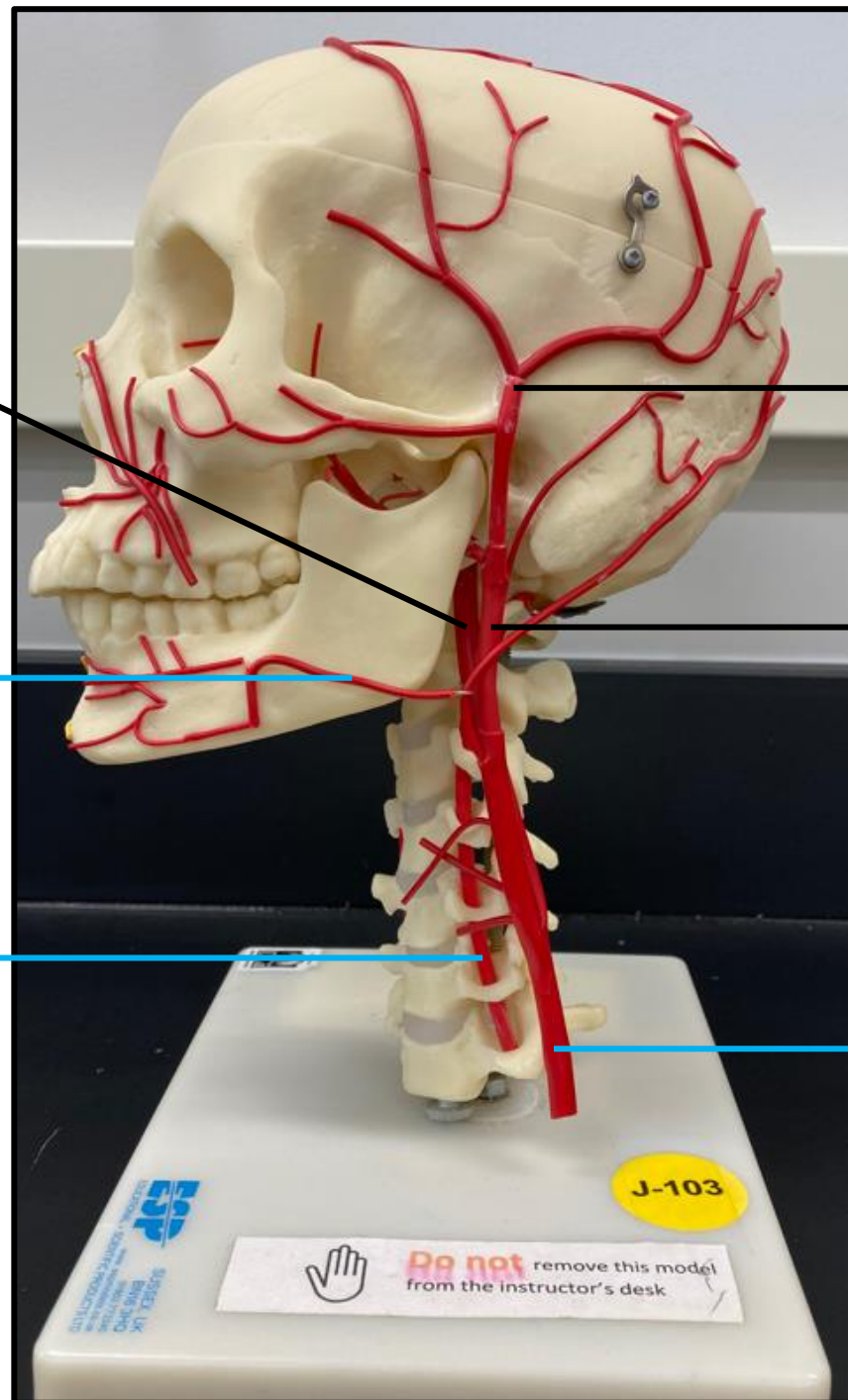

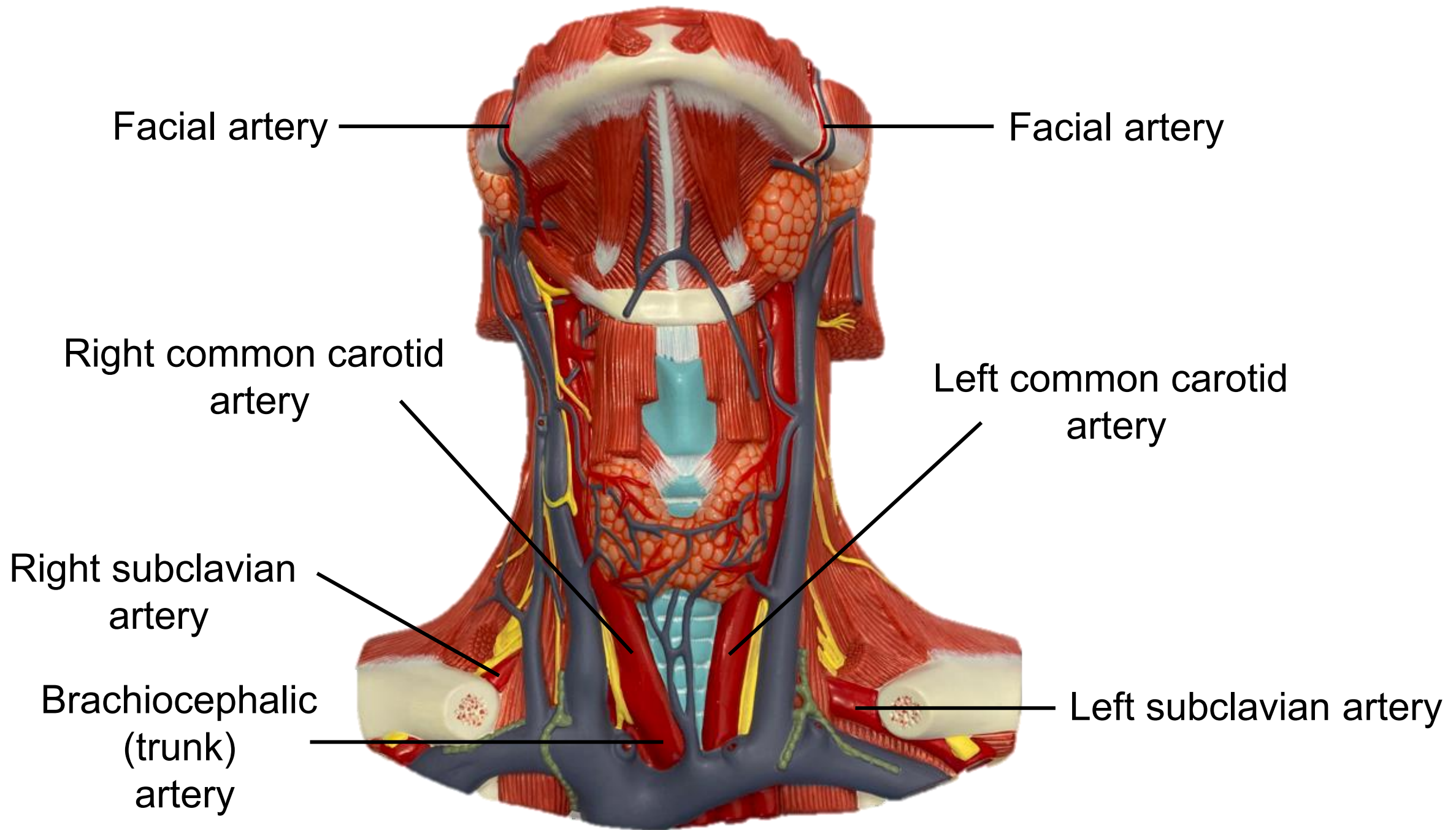

Right common carotid
artery

Left common carotid
artery

Right subclavian
artery

Left subclavian
artery

Brachiocephalic (trunk)
artery

Aortic arch

Ascending aorta





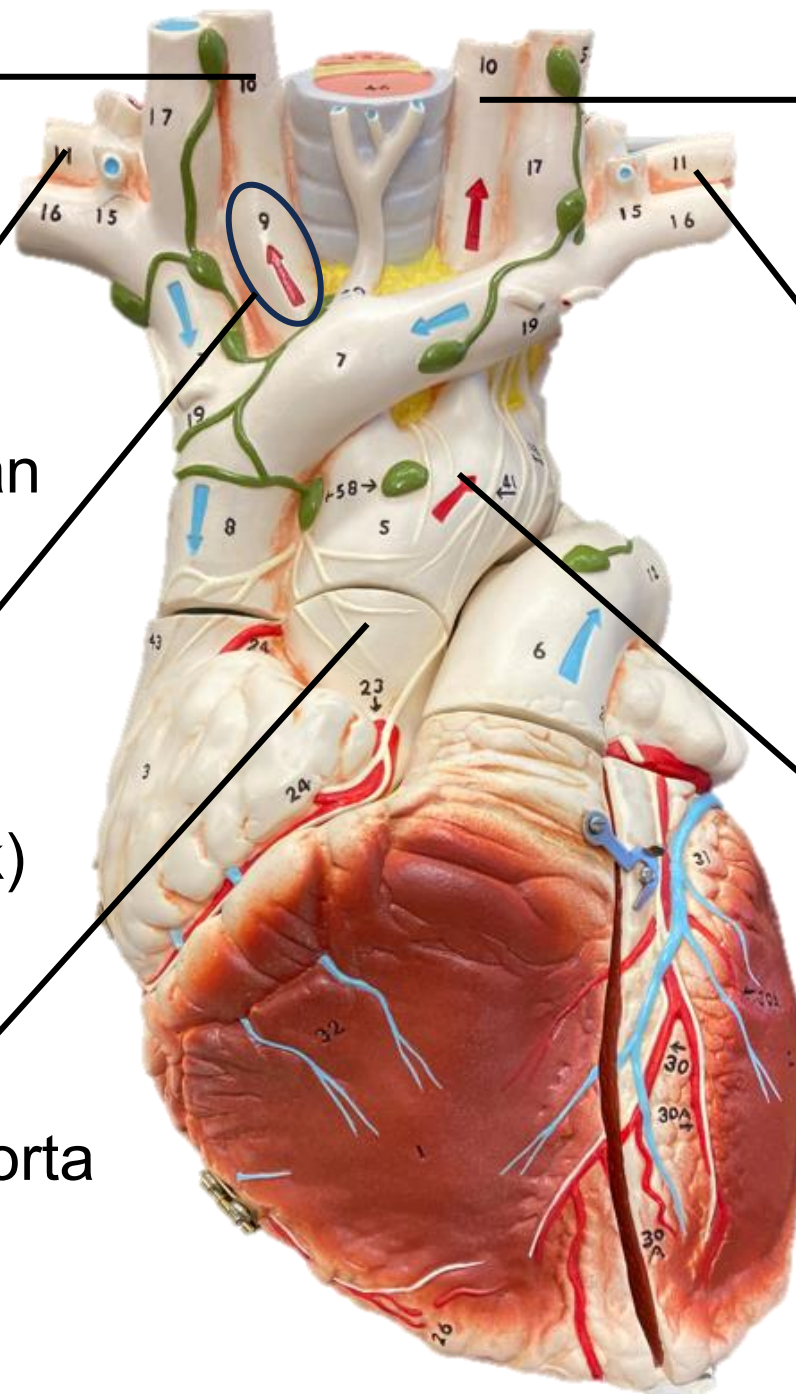

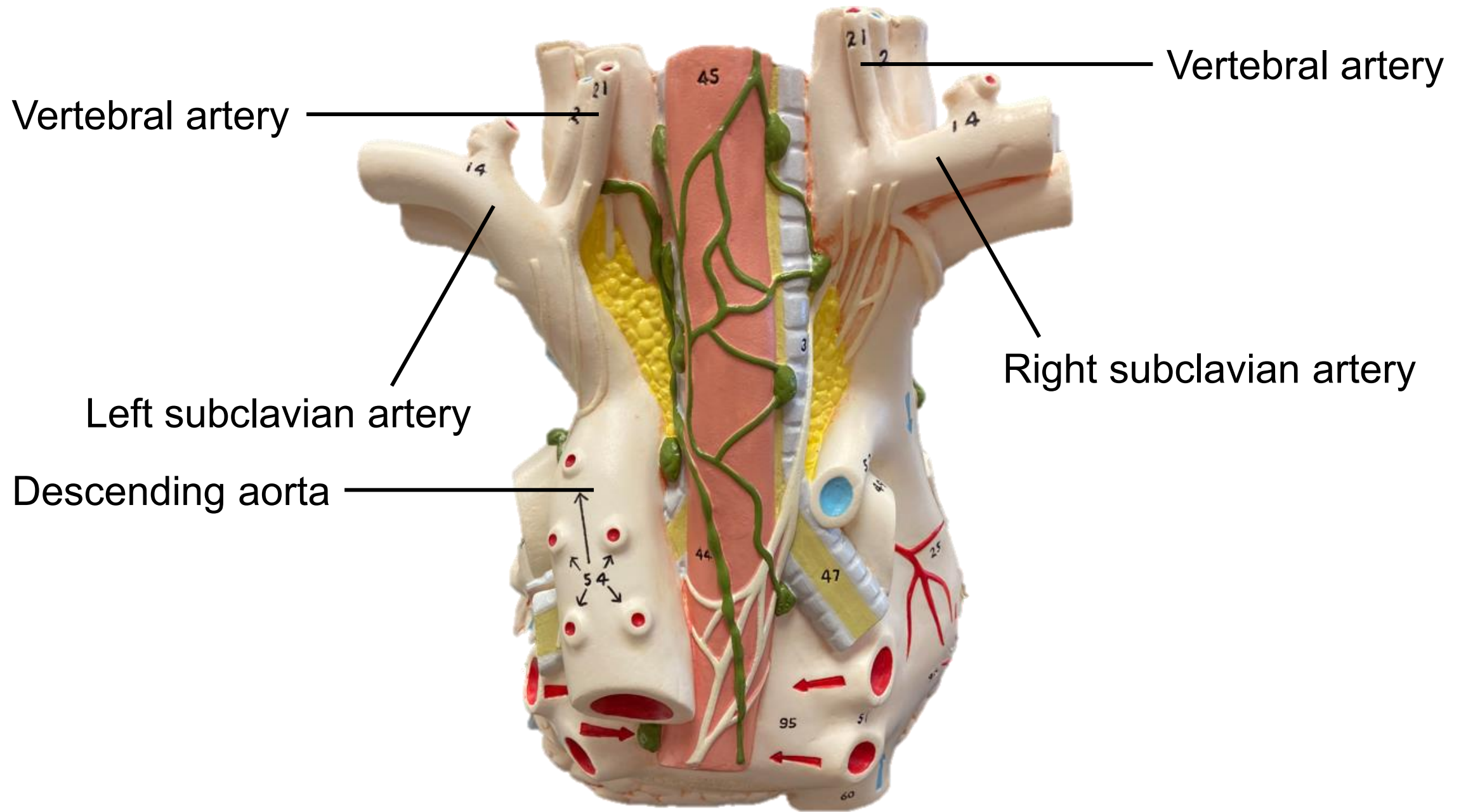

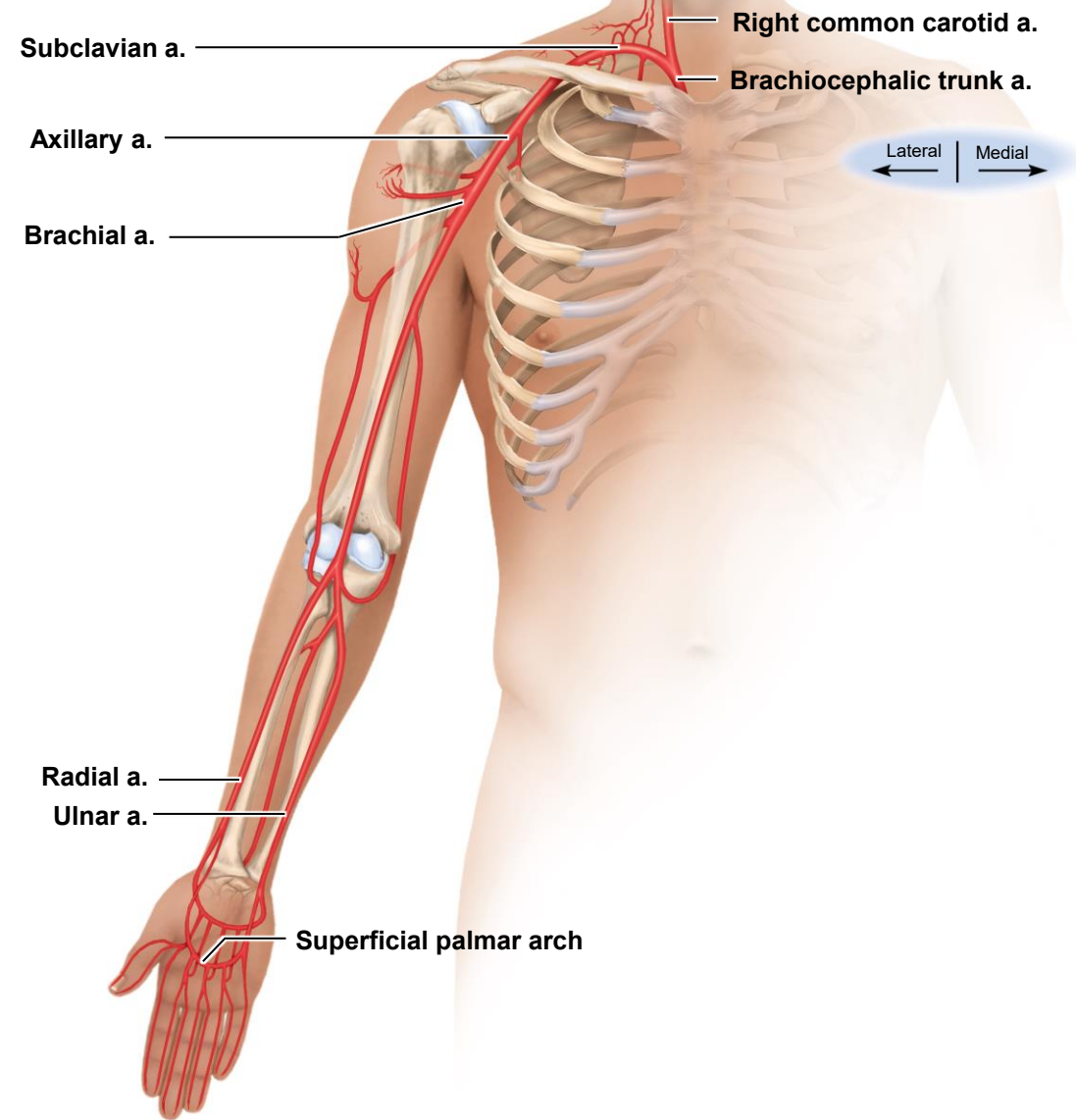

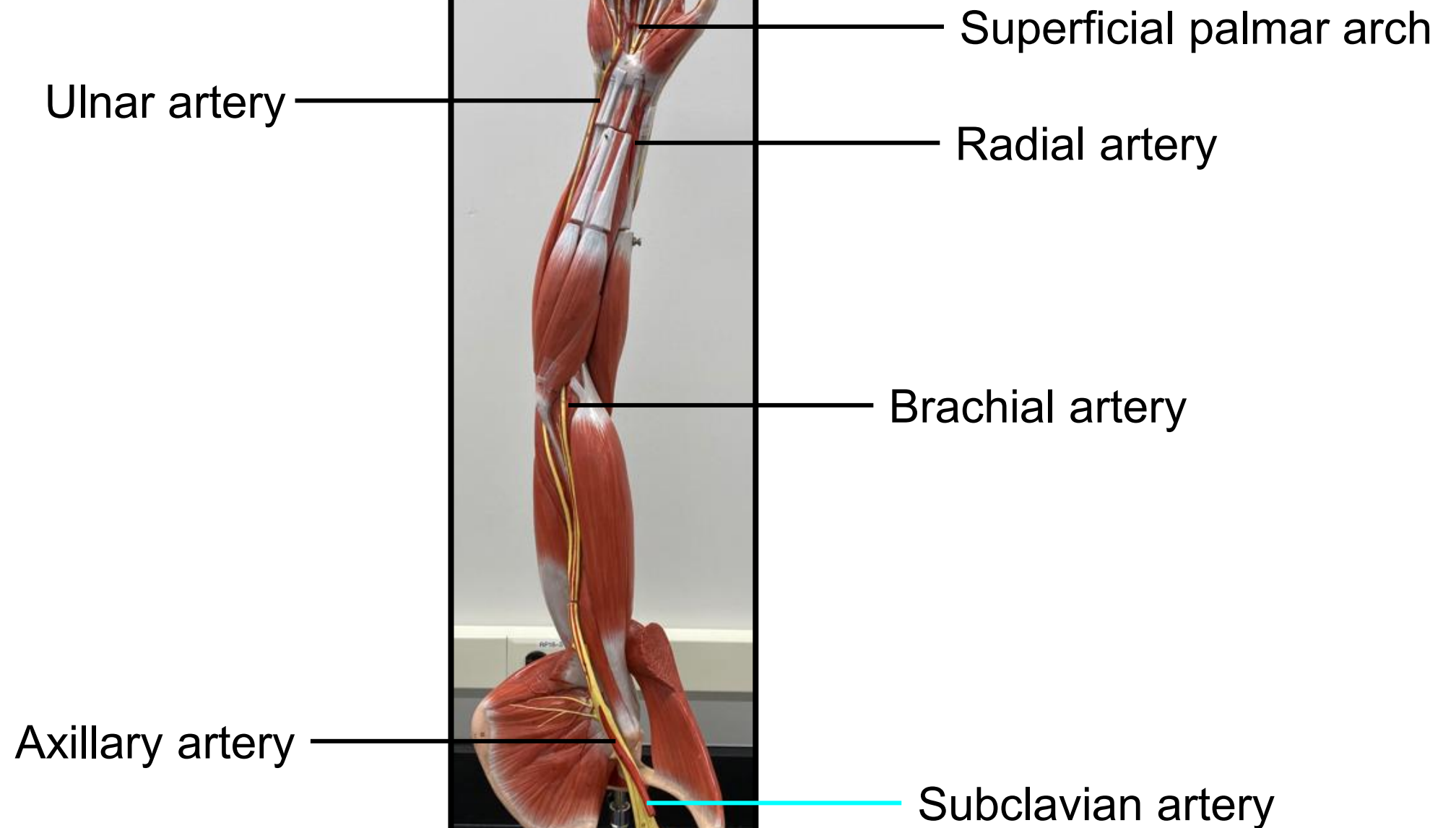

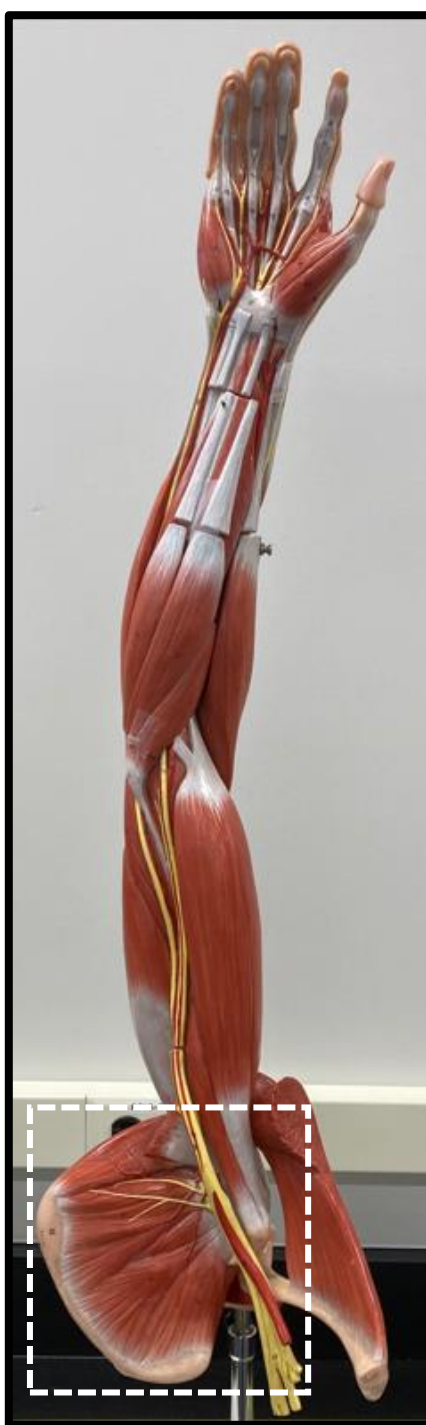

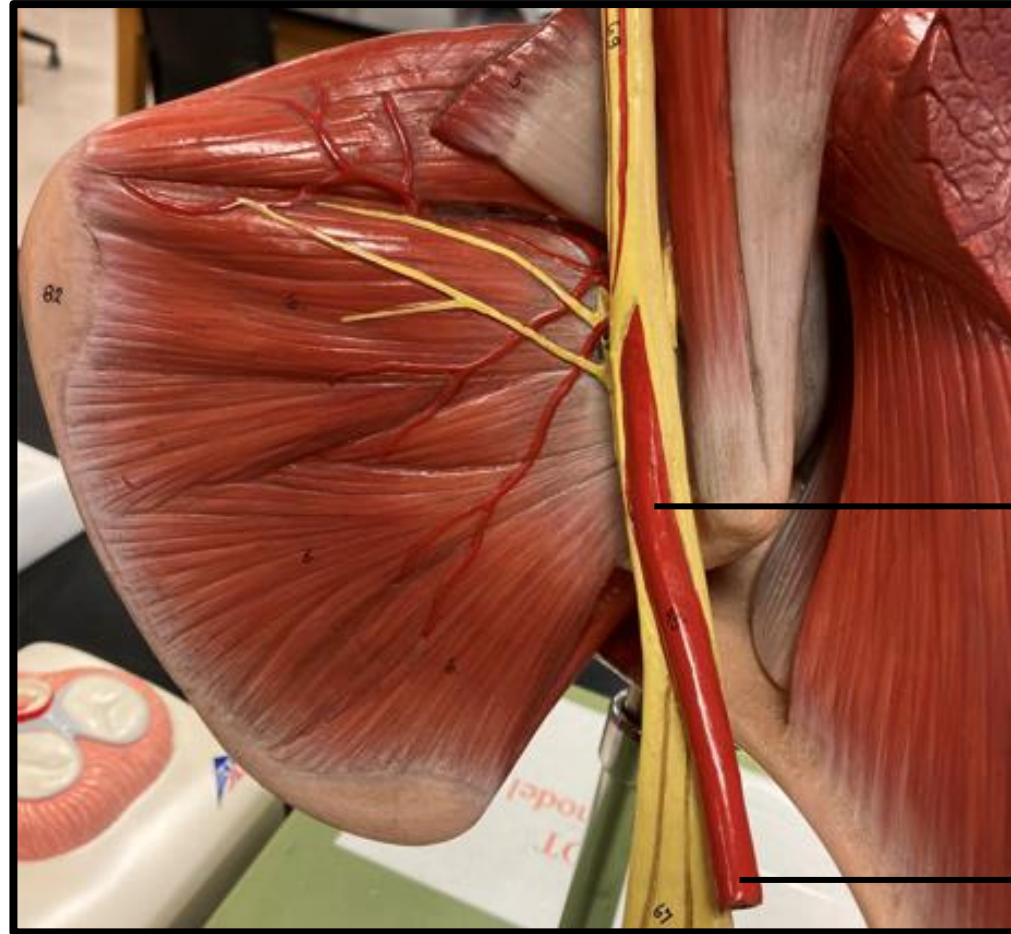

Axillary artery

Subclavian artery



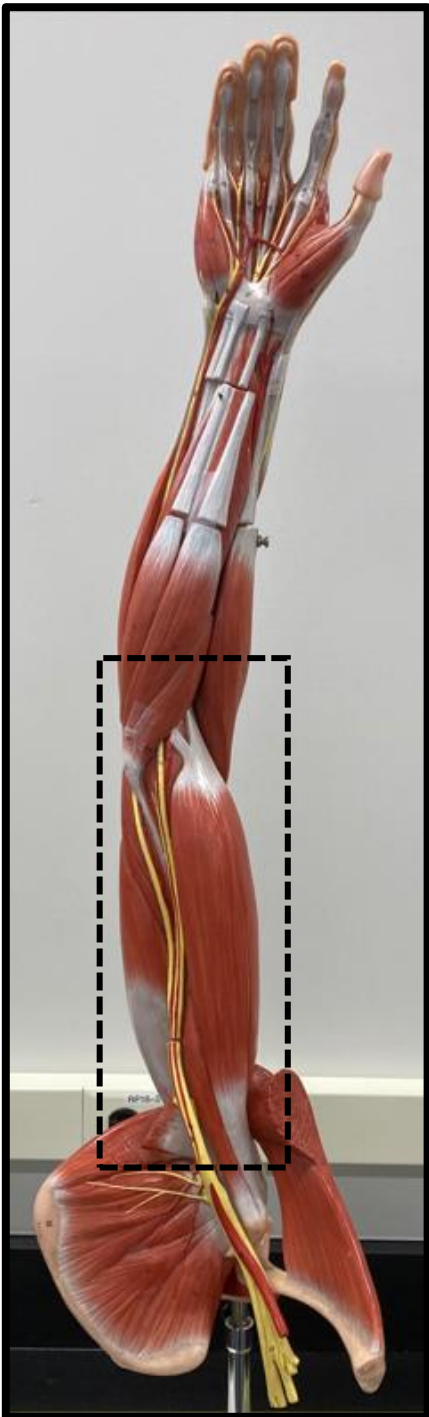

Brachial artery



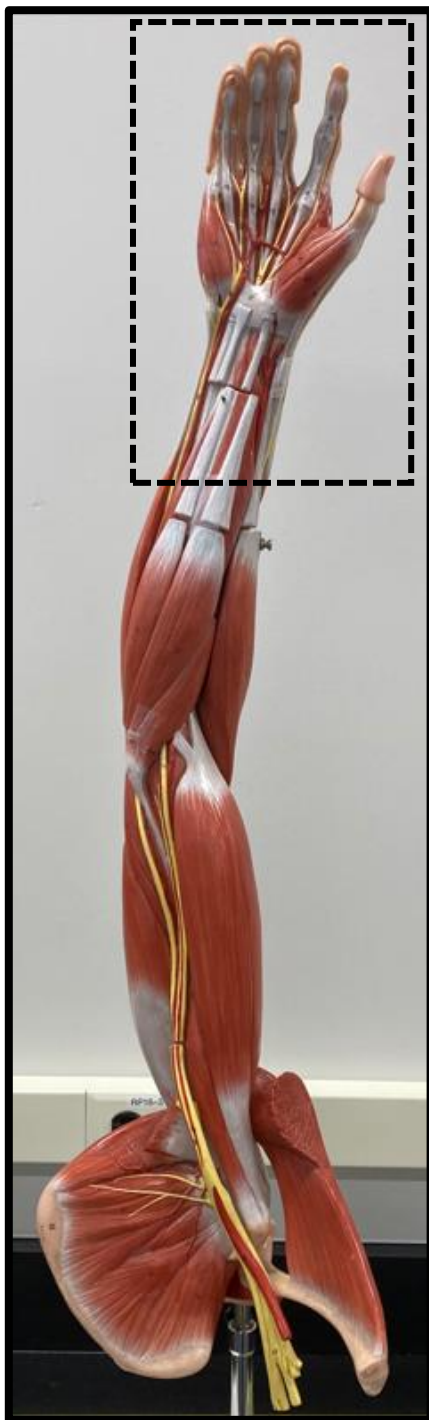

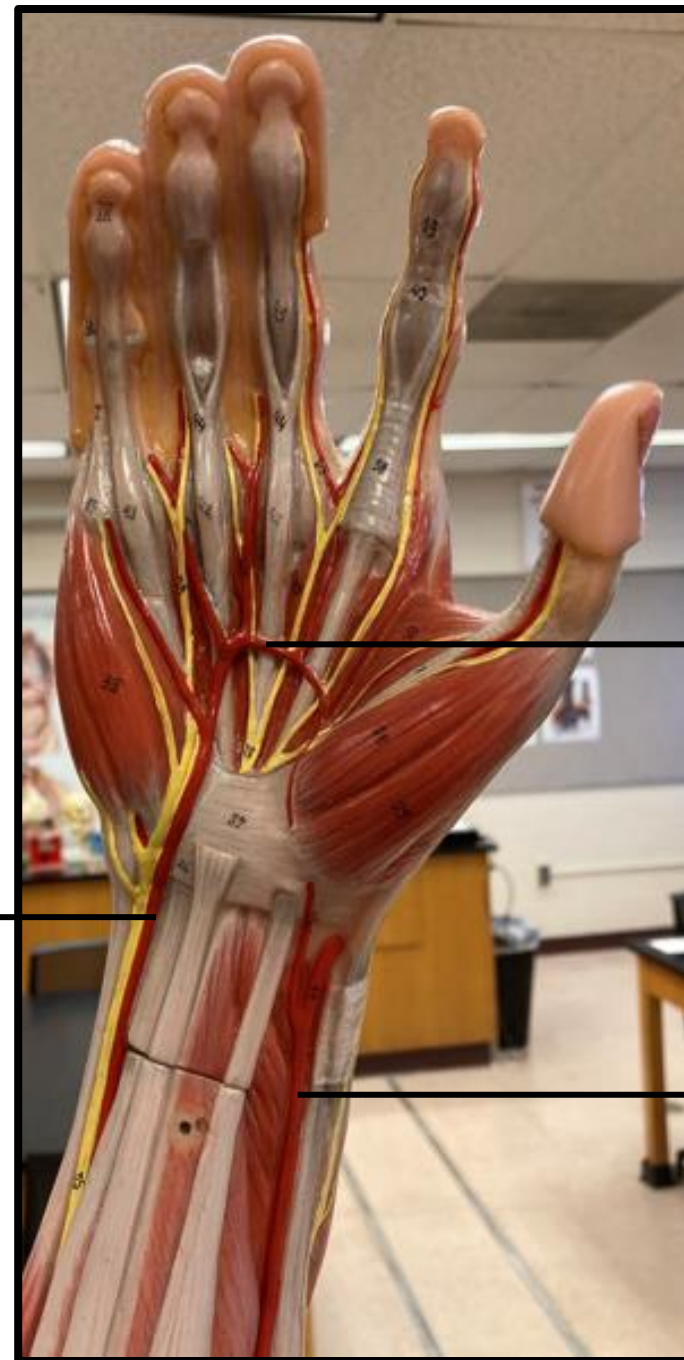

Superficial
palmar arch

Ulnar artery

Radial artery

Left
subclavian artery

Axillary artery

Brachial artery



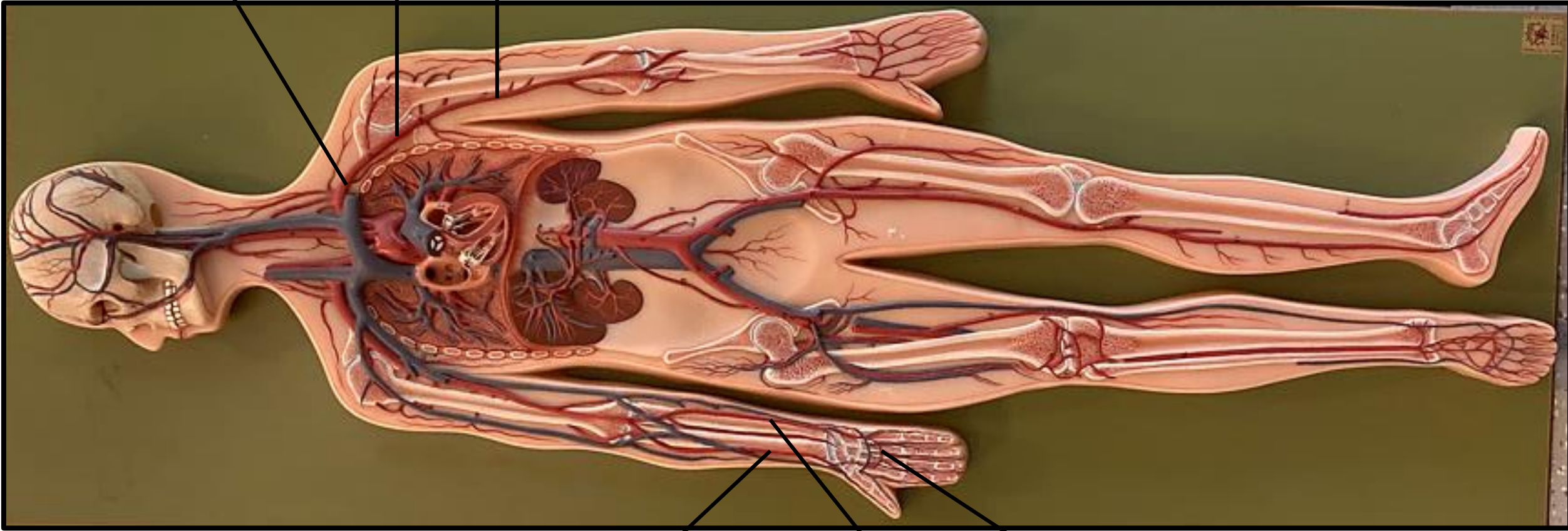

Radial artery

Ulnar artery

Superficial palmar arch





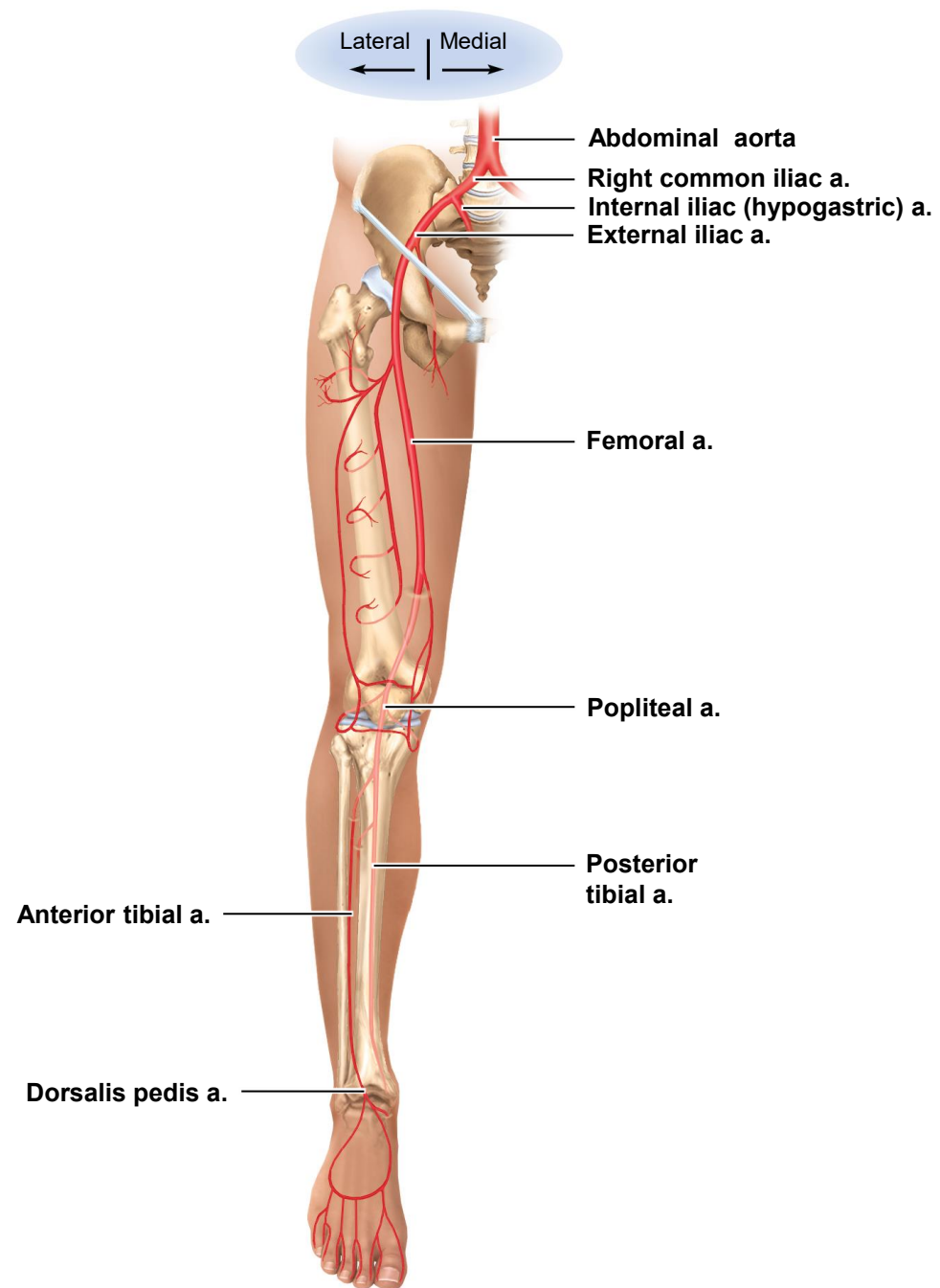

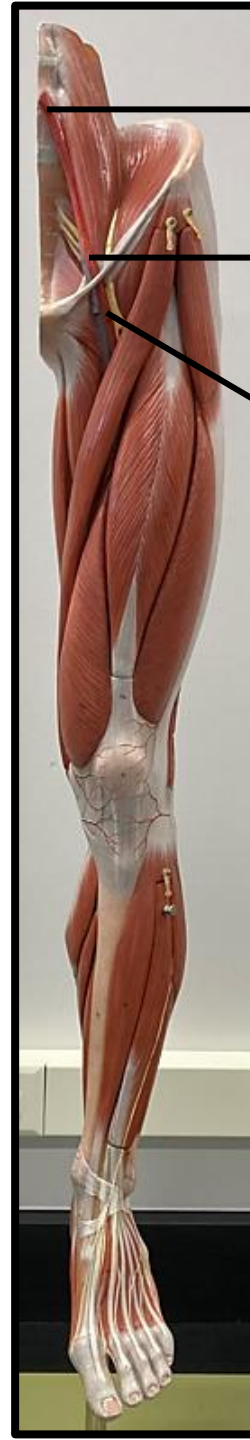

Left common iliac artery

External iliac artery

Femoral artery



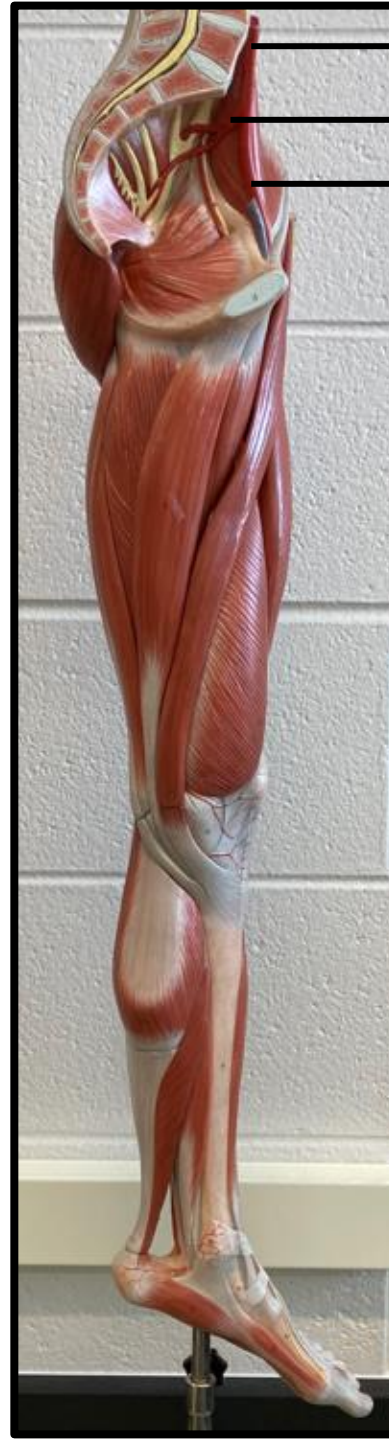

- Left common iliac artery
- Internal iliac (hypogastric) artery
- External iliac artery



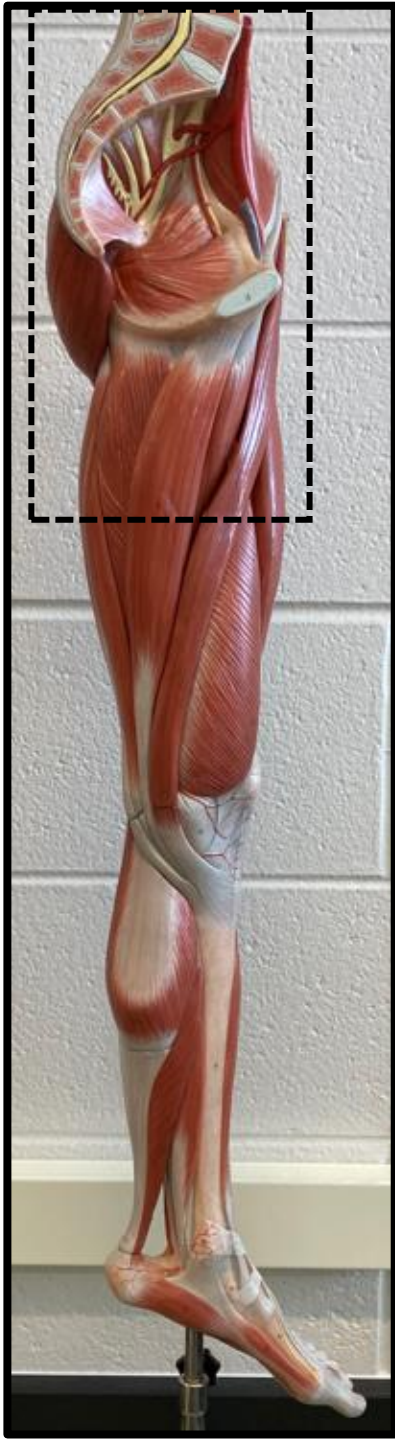

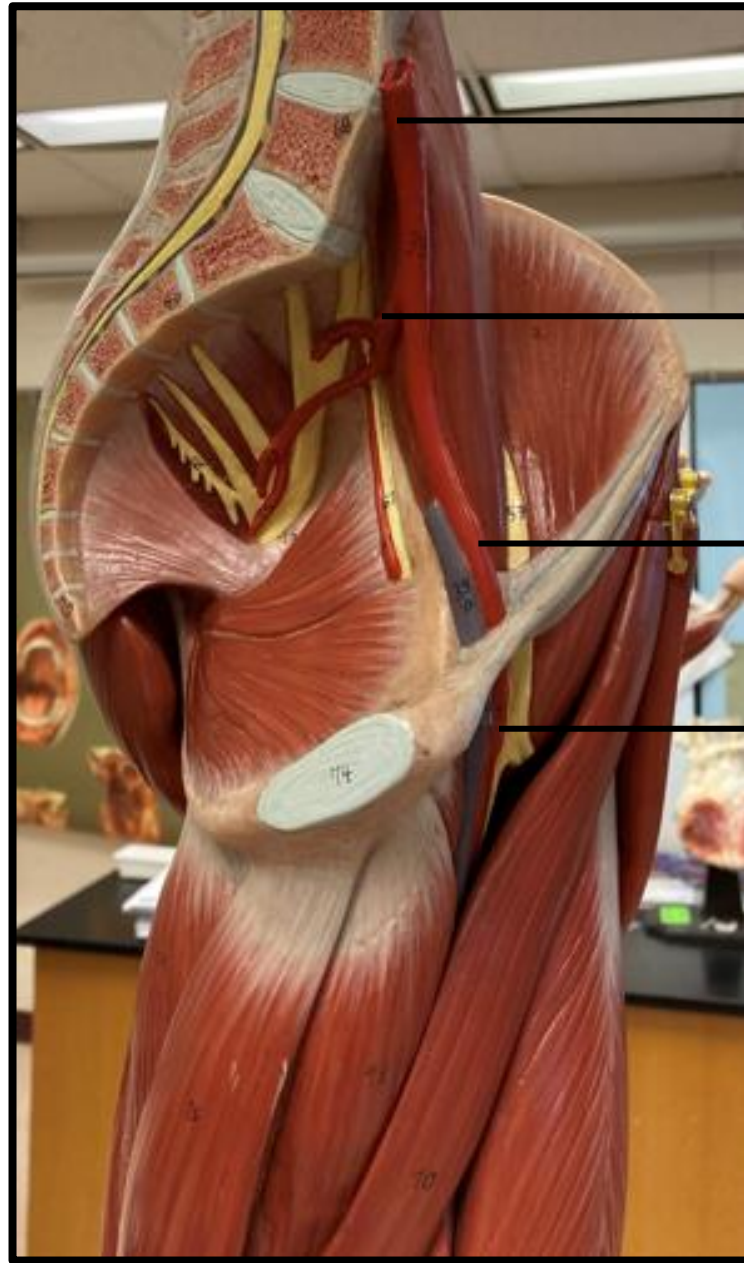

Left common iliac artery

Internal iliac (hypogastric) artery

External iliac artery

Femoral artery



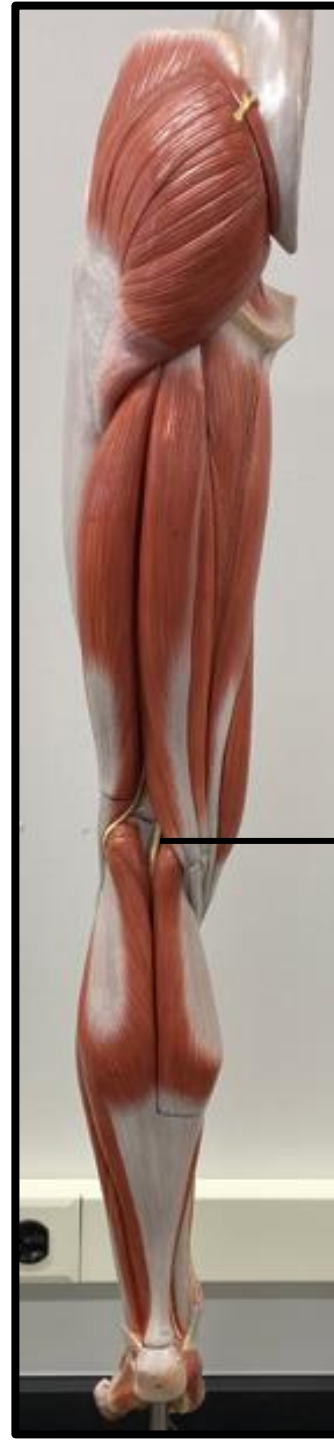

Popliteal artery



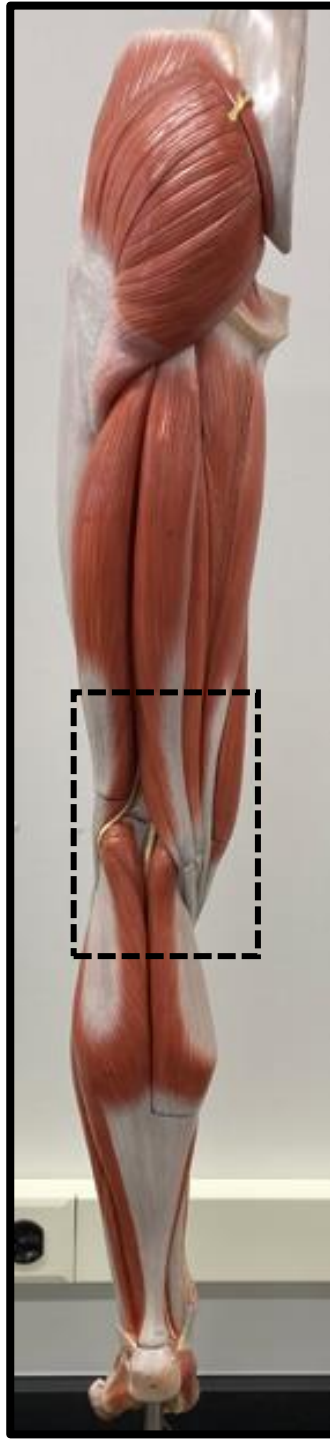

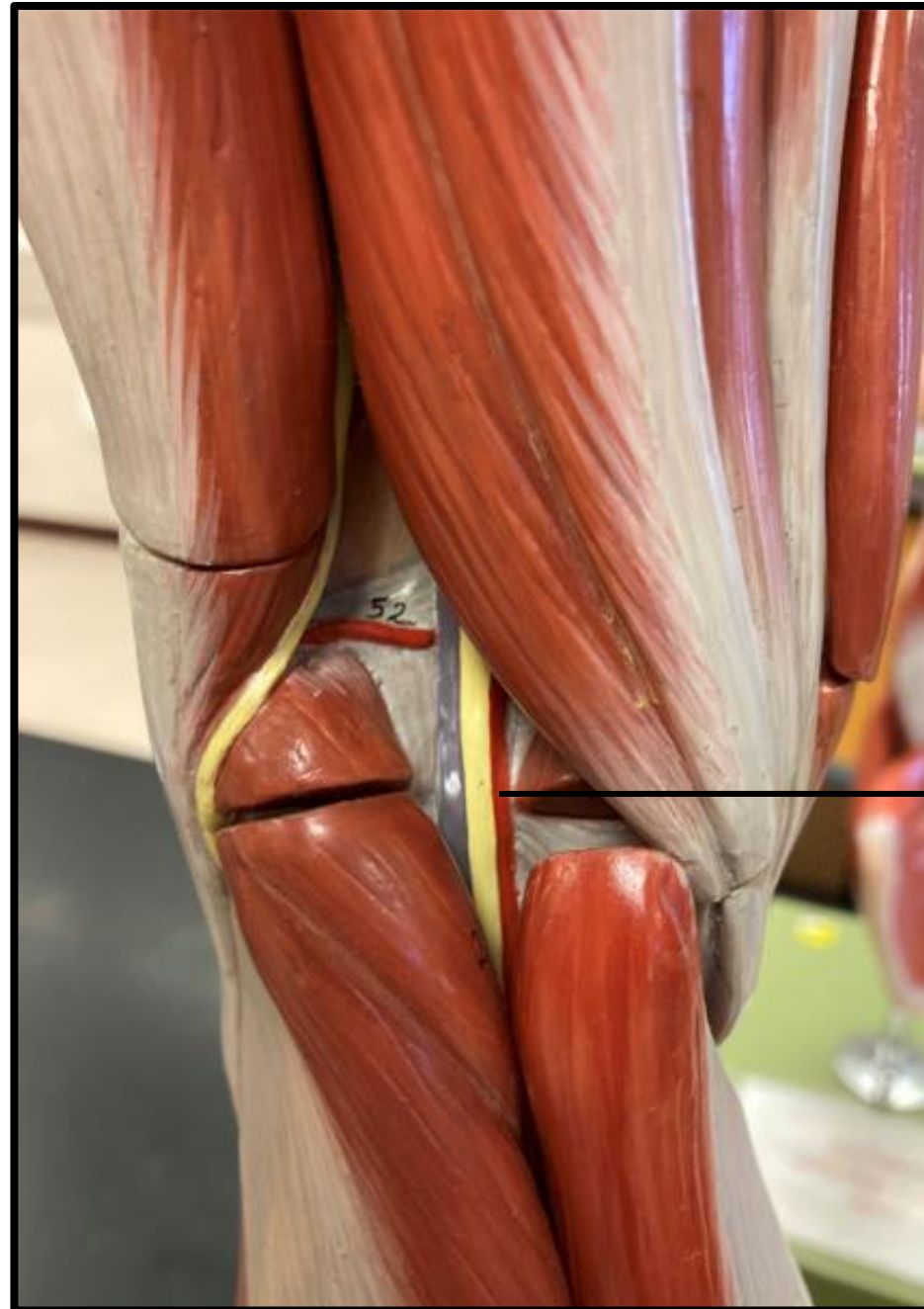

Popliteal artery

Posterior tibial artery



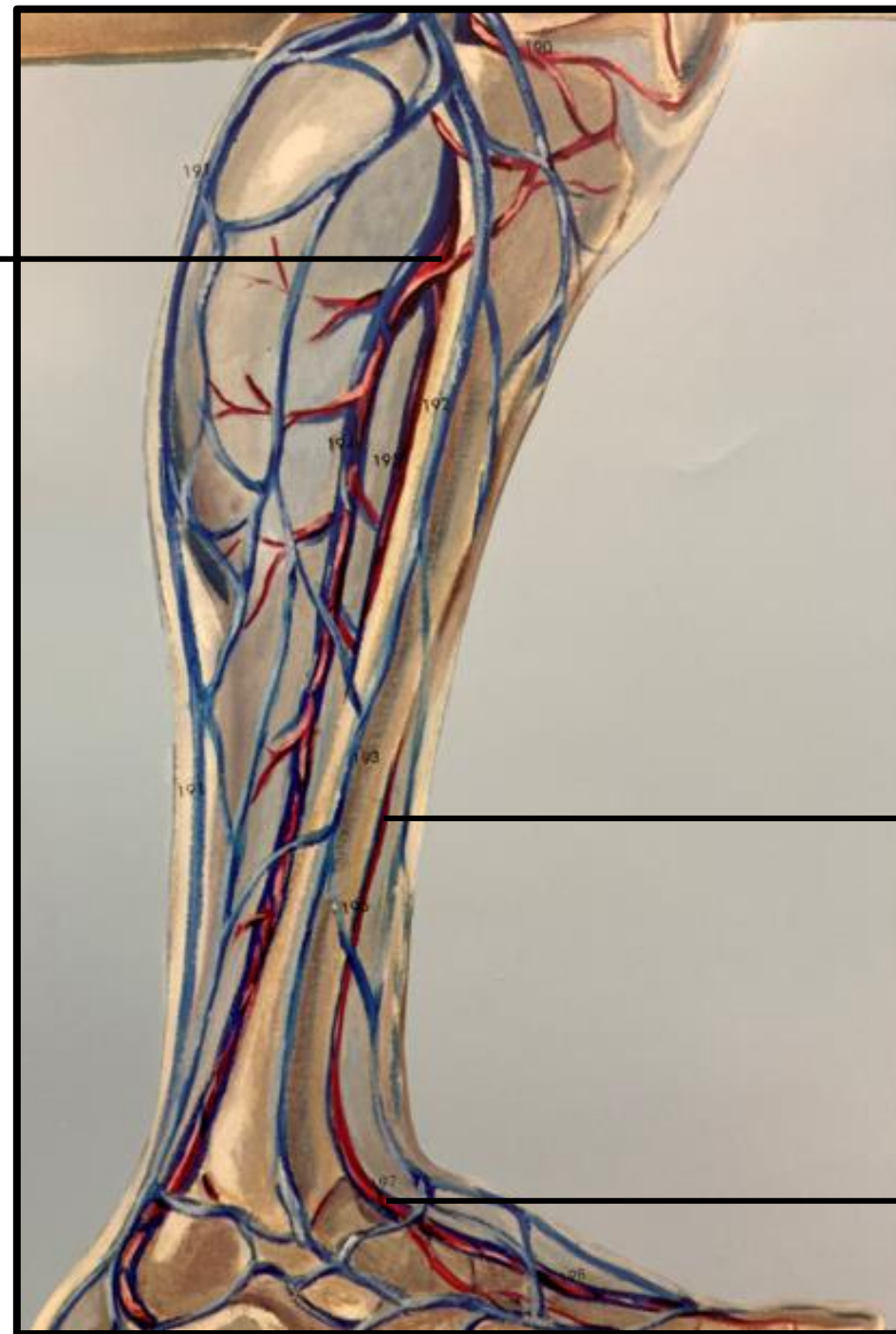

Anterior tibial artery

Dorsalis pedis artery





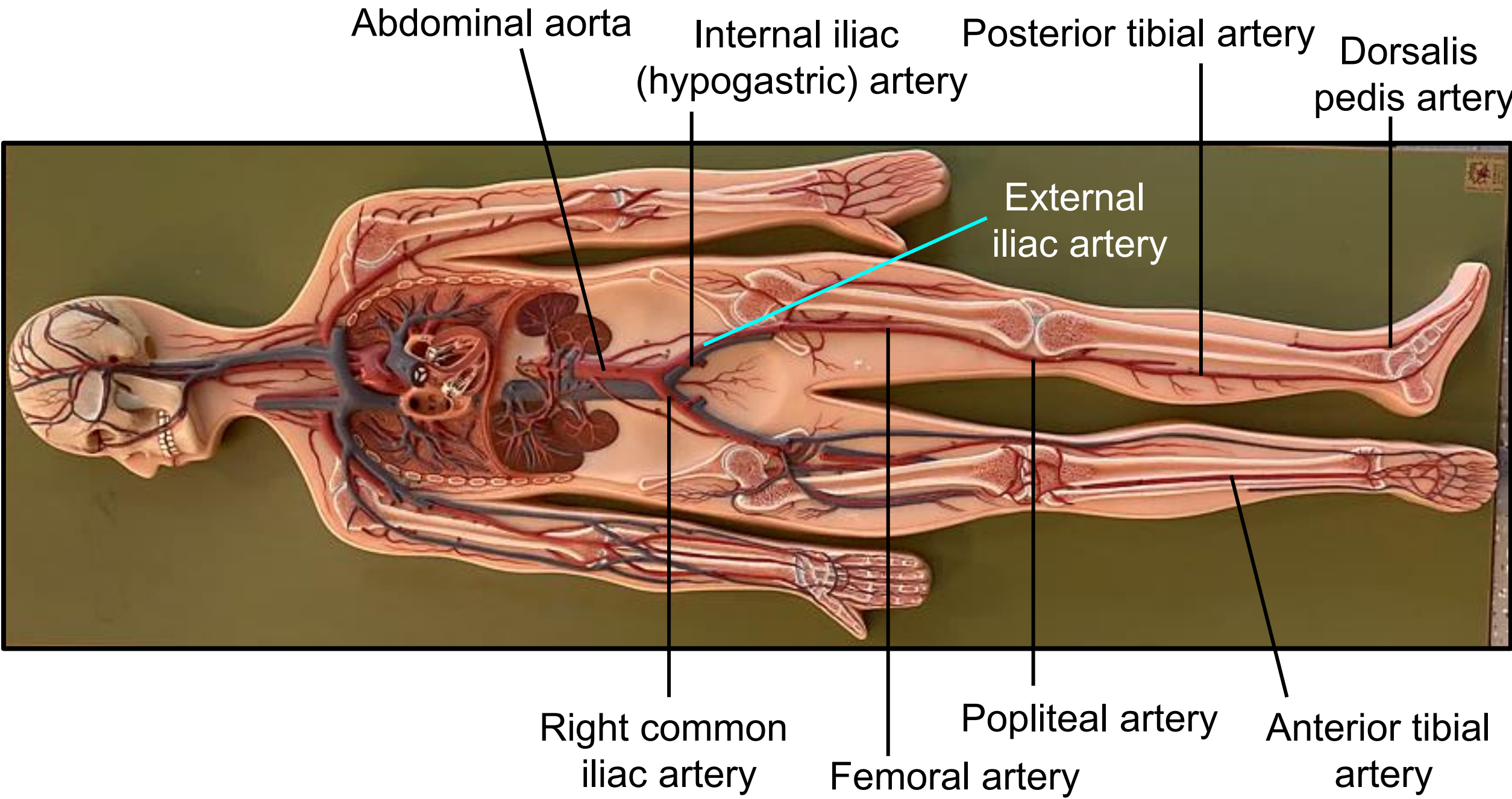

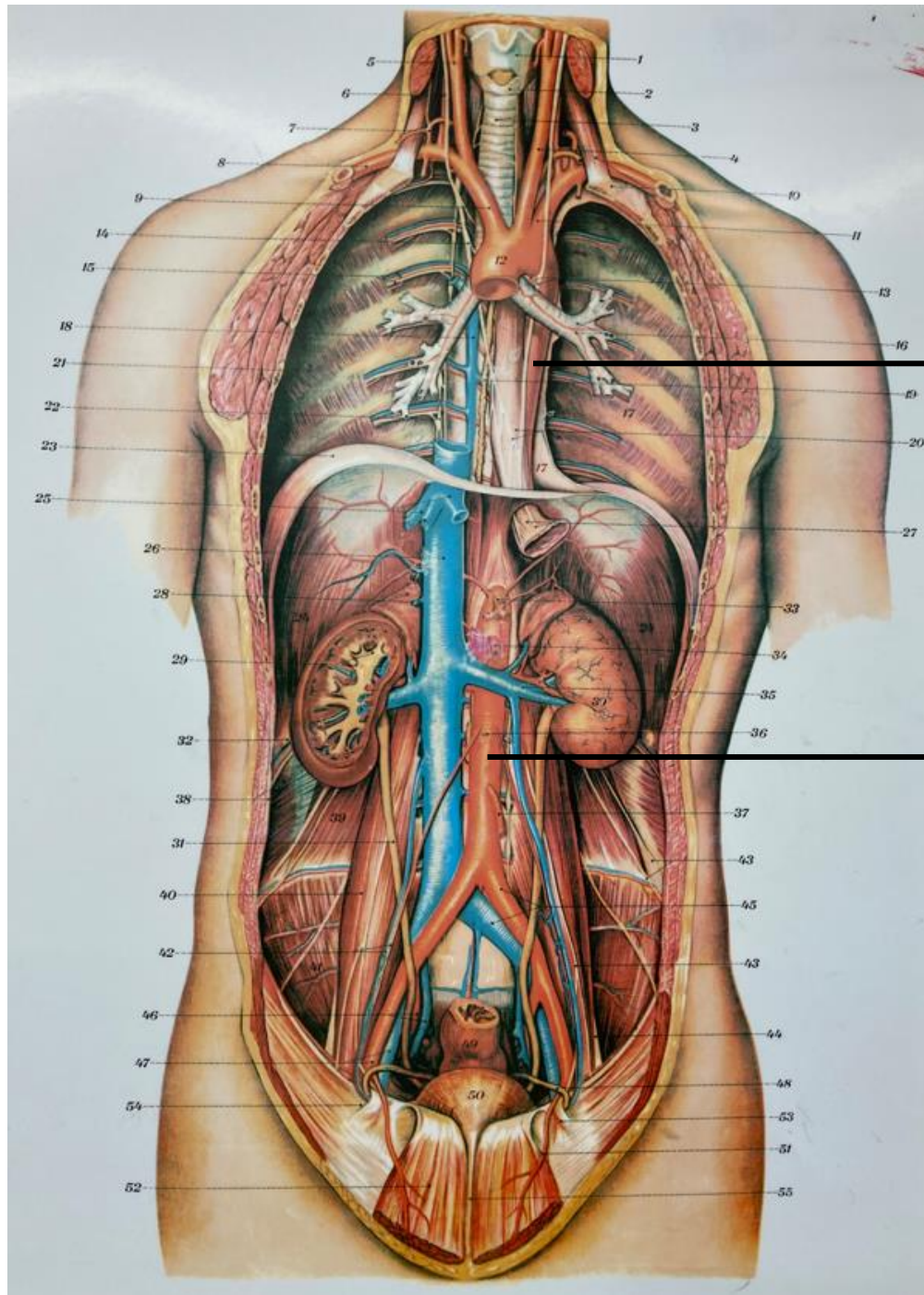

Thoracic aorta

Abdominal aorta

Renal artery

Celiac (trunk) artery

Superior mesenteric artery

Inferior mesenteric artery

